



Necrotizing Fasciitis: An Aggressive Skin Condition-An Updated Overview, Diagnosis, Management, And Nursing Interventions

1-Sultan Sulaiman Alshammari,²-Naif Khalaf Saeid Alshammari,³-Mutariah Mishlah Lafi Alshammari,⁴-Alhunuf Mashi Alhumaydan Alshamri,⁵-Sheemah Mishleh Lafi Alshammari,⁶-Ahlam Muqbil Didan Alshammry,⁷-Manal Manaja Almutairi,⁸-Sanaa Mohammed Alshammari ,⁹- Badria Eid Aljhoiny,¹⁰-Wadyan Abdu Alrahman Almetehi,¹¹-Hamdah Sohimanalshamre ,¹²-Amal Mohammad Alshammry,¹³-Jawaher Masoud Ali Alazmi,¹⁴-Abdullah Saeed Alshammari

¹ Ksa, Ministry Of Health, Hail Health Cluster

² Ksa, Ministry Of Health, Hail Health Cluster

³ Ksa, Ministry Of Health, Taba Health Care Center

⁴ Ksa, Ministry Of Health, Taba Health Care Center

⁵ Ksa, Ministry Of Health, Hail General Hospital

⁶ Ksa, Ministry Of Health, Tabah Health Care Center

⁷ Ksa, Ministry Of Health, Prince Mohammed Bin Abdulaziz Hospital

⁸ Ksa, Ministry Of Health, Prince Mohammed Bin Abdulaziz Hospital

⁹ Ksa, Ministry Of Health, Old Airport Health Center

¹⁰ Ksa, Ministry Of Health, Hail Health Cluster Old Airport Health Center

¹¹ Ksa, Ministry Of Health, Leptis Health Center Hail

¹² Ksa, Ministry Of Health, Hail Health Cluster Qafar Health Center

¹³ Ksa, Ministry Of Health, Hail General Hospital In Hail

¹⁴ Ksa, Ministry Of Health, Hail Health Crisis And Disasters Center

Abstract:

Background: Necrotizing fasciitis (NF) is a rapidly progressing soft tissue infection that causes extensive tissue destruction. Its polymicrobial etiology and association with comorbidities such as diabetes and alcoholism exacerbate its severity. Despite its rarity, NF carries high morbidity and mortality rates, necessitating immediate medical attention.

Aim: This article provides an updated overview of NF, emphasizing diagnosis, management, and nursing interventions to improve patient outcomes.

Methods: A comprehensive review of recent literature on NF's etiology, pathophysiology, diagnosis, and treatment strategies was conducted. This included examining clinical evaluation tools, imaging modalities, surgical procedures, and antimicrobial regimens. Nursing interventions, including patient monitoring and postoperative care, were also reviewed.

Results: NF primarily involves gram-positive cocci, such as *Staphylococcus aureus* and *Streptococcus* species, but polymicrobial infections are common. Early diagnosis using tools like the Laboratory Risk Indicator for Necrotizing Infection (LRINEC) score and imaging significantly improves outcomes. Surgical debridement, aggressive antimicrobial therapy, and intensive care are critical components of treatment. Nursing interventions play a pivotal role in managing pain, ensuring nutritional support, and monitoring for complications.

Conclusion: Early recognition and intervention in NF are essential for reducing morbidity and mortality. Comprehensive management requires multidisciplinary collaboration, with nurses playing a vital role in patient care and recovery. Future research should focus on refining diagnostic tools and treatment protocols to enhance outcomes.

Keywords: necrotizing fasciitis, soft tissue infection, diagnosis, surgical debridement, nursing interventions, LRINEC score.

Received: 05 October 2023 **Revised:** 19 November 2023 **Accepted:** 02 December 2023

Introduction:

Necrotizing fasciitis (NF) is a severe and rapidly progressing soft tissue infection characterized by the destruction of muscle fascia and subcutaneous tissues. This condition typically advances along the fascial plane, an area with a limited blood supply, leaving the overlying tissues unaffected in the early stages. This characteristic can complicate early diagnosis and delay necessary surgical intervention. As the infection continues to spread, it affects the fascia and the peri-fascial planes, subsequently causing secondary infections in the adjacent skin, soft tissues, and muscles. Necrotizing fasciitis may result from post-surgical complications, invasive medical procedures, or even minor interventions such as phlebotomy. The infection is usually polymicrobial in nature, with the involved organisms often producing gas. Gram-positive cocci, particularly strains of *Staphylococcus aureus* and *Streptococcus* species, are the most common causative agents in these infections. Additionally, mixed infections involving both gram-negative and anaerobic bacteria can also be observed. Necrotizing fasciitis can lead to rapid systemic deterioration, making prompt identification and treatment crucial. Its occurrence is frequently noted in individuals with underlying conditions such as diabetes and alcoholism, and patients with liver cirrhosis are also at a heightened risk. Overall, the aggressive nature of necrotizing fasciitis demands immediate medical attention, as delays in diagnosis or intervention can lead to significant morbidity and mortality [1][2][3].

Etiology:

Necrotizing fasciitis is an acute, rapidly progressing infection that usually develops over the course of several days. In approximately 80% of cases, it results from bacterial invasion through a breach in the skin, which allows the pathogen access to deeper tissues. The infection often originates at a single site, with *Staphylococcus aureus* and *Streptococcus* species being the predominant causative organisms. These gram-positive cocci are responsible for the majority of cases of necrotizing fasciitis, though mixed infections can also occur, often involving a combination of gram-negative and anaerobic bacteria. Polymicrobial infections are particularly common in cases associated with trauma or surgical wounds. Risk factors for developing necrotizing fasciitis include chronic conditions such as diabetes, which can impair immune response and facilitate the spread of infection. A history of alcohol abuse is another significant predisposing factor, as it may compromise the body's ability to mount an effective immune response. Additionally, individuals with liver cirrhosis are at an elevated risk, likely due to impaired liver function and compromised vascular integrity. The mixed microbial nature of the infection, with both aerobic and anaerobic organisms contributing to the disease process, underscores the complexity of treatment, which requires appropriate antimicrobial therapy to address all potential pathogens [4][5].

Epidemiology:

Necrotizing fasciitis is a rare, but potentially devastating condition, with an incidence of approximately 0.4 cases per 100,000 individuals annually in the United States. The prevalence can vary depending on geographic location, with some areas reporting rates as high as 1 case per 100,000 people. Despite its low incidence, necrotizing fasciitis represents a significant cause of morbidity and mortality, with outcomes largely influenced by the speed of diagnosis and intervention. The condition is more common in individuals with underlying comorbidities such as diabetes, liver disease, and immunosuppression, which can predispose individuals to infections and complicate the body's response to treatment. Given the rapid progression of the disease and the potential for severe systemic involvement, the incidence of necrotizing fasciitis remains a critical concern for healthcare providers, especially in settings where patients with risk

factors are prevalent. While the global incidence remains relatively low, the high mortality rate and the severity of the condition make it an important target for research, particularly in efforts to improve early detection and therapeutic strategies [6][7].



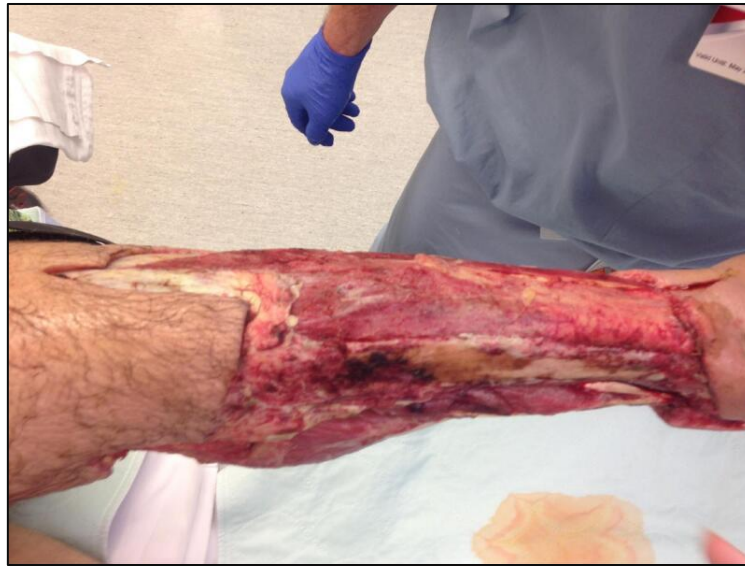

Figure 1: Necrotizing Fasciitis.

Pathophysiology:

Necrotizing fasciitis is characterized by a rapid and aggressive infection that initially involves the fascial plane, a connective tissue structure with poor blood supply. The infection spreads along this plane, often sparing the overlying skin initially, which delays diagnosis and intervention. Over the course of several days, however, the overlying skin begins to exhibit signs of infection, transitioning from a normal appearance to a erythematous, reddish-purple, or bluish-gray hue. The texture of the skin becomes indurated and swollen, and it may appear shiny and warm to the touch. At this stage, the affected area becomes highly tender, with pain often out of proportion to the observable symptoms. As the infection progresses, the skin begins to break down, developing bullae and progressing to cutaneous gangrene within 3 to 5 days. The pain in the affected area may diminish due to thrombosis of small blood vessels and the destruction of superficial nerves within the subcutaneous tissues. As the infection advances, systemic symptoms such as fever, tachycardia, and signs of sepsis emerge, indicating widespread tissue involvement. Infections are typically polymicrobial, involving both aerobic and anaerobic bacteria. Common pathogens include *Clostridium*, *Bacteroides*, *Proteus*, *Klebsiella*, *Peptostreptococcus*, and *Pseudomonas*. These organisms spread rapidly through the subcutaneous tissues and deep fascial planes, leading to vascular occlusion, tissue necrosis, and ischemia, which ultimately contribute to the severity of the condition [8].

Histopathology:

Histopathological examination of tissue obtained during surgical debridement in cases of necrotizing fasciitis typically reveals extensive necrosis within the superficial fascial layer. The majority of small and medium-sized blood vessels within the affected tissues are found to be thrombosed, leading to impaired blood flow and further contributing to tissue ischemia. Inflammatory infiltrates, primarily composed of neutrophils, are observed within both the fascia and the subcutaneous tissues. These inflammatory cells are indicative of the body's immune response to the infection, though the ongoing tissue destruction often overwhelms the body's ability to mount an effective defense. Additionally, vasculitis of small vessels is commonly seen, which contributes to the thrombosis and further exacerbates ischemia. The surrounding fat tissue undergoes extensive necrosis, and the glands within the dermis and subcutaneous tissues also show signs of necrosis. Gram staining of tissue samples typically reveals clusters of microorganisms, including a variety of pathogens consistent with the polymicrobial nature of the infection. This

histopathological pattern is characteristic of necrotizing fasciitis and provides valuable diagnostic information that helps guide the appropriate therapeutic interventions [8].

History and Physical:

Necrotizing soft tissue infections are characterized by severe pain disproportionate to the presenting symptoms, often accompanied by systemic signs of sepsis, which distinguishes them from non-necrotizing infections. Clinical signs of necrotizing infections may include tenderness that extends beyond the erythematous borders, the presence of crepitus, and cellulitis. The occurrence of bullae, ecchymotic skin changes, and sensory disturbances such as dysesthesia or paresthesia should raise suspicion for necrotizing infections. Subcutaneous emphysema and crepitus are frequently observed and are almost pathognomonic for these infections. Additionally, anesthesia may develop in certain areas due to nerve fiber damage. The infection can escalate rapidly, often within a matter of hours, necessitating a high index of suspicion when patients present with intense pain. Early recognition is critical due to the rapid progression and severe outcomes associated with necrotizing fasciitis. Prompt identification through a thorough clinical evaluation and immediate intervention is essential for improving patient prognosis and reducing the likelihood of systemic complications, such as sepsis and multi-organ failure [9][10][11].

Evaluation:

Prompt and aggressive management is required for rapidly progressing skin or soft tissue infections due to the challenges in distinguishing necrotizing from non-necrotizing infections. The Laboratory Risk Indicator for Necrotizing Infection (LRINEC) score, introduced in 2004, assists in differentiating necrotizing soft tissue infections (NSTIs) from other severe soft tissue infections. The score is based on six critical variables: C-reactive protein (CRP), total white blood cell count (WBC), hemoglobin levels, sodium, creatinine, and glucose. Specific thresholds for each parameter are assigned scores, with higher scores correlating with an increased likelihood of NSTIs. A score of 6 offers a positive predictive value of 92% and a negative predictive value of 96%, while a score of 8 or higher indicates a 75% probability of necrotizing infection. Although this scoring system enhances diagnostic accuracy, the diagnosis remains primarily clinical. Imaging modalities can provide supplementary information when the diagnosis is uncertain. Computed tomography (CT) has superior sensitivity compared to plain X-rays in identifying NSTIs, while plain X-rays are often limited to detecting generalized soft tissue thickening and opacity. Further diagnostic measures, such as probing with a finger or performing aspiration and Gram staining, can be employed to identify necrotic tissue. However, it is imperative that diagnostic tests, including imaging, should not delay immediate surgical intervention when necrotizing fasciitis is suspected [9][10][11].

Treatment / Management:

Patients diagnosed with necrotizing fasciitis should be promptly transferred to the intensive care unit (ICU) due to the life-threatening nature of the infection. Sepsis typically leads to refractory hypotension and widespread capillary leakage, necessitating aggressive fluid resuscitation and the use of inotropic agents to maintain blood pressure. The patient should be kept NPO (nothing by mouth) until evaluated by the surgical team, as surgery is critical to managing the infection. Post-operatively, nutrition becomes essential to address the severe negative protein balance caused by catabolism. Enteral nutrition should be initiated once the patient is hemodynamically stable to support recovery and reduce the risks of malnutrition. Early diagnosis and differentiation between necrotizing and non-necrotizing infections are crucial to determining the appropriate course of treatment. Empiric broad-spectrum antibiotic therapy should be initiated as soon as possible. This includes adequate surgical intervention for abscess drainage and debridement, as well as identification of the infection-causing pathogens to adjust antimicrobial therapy. Recommended antimicrobial regimens for necrotizing fasciitis include a combination of Imipenem (1 g every 6–8 hours), daptomycin (6 mg/kg daily), and clindamycin (600–900 mg four times daily), or alternatives such as Piperacillin/tazobactam (3.375 g every 6 hours or 4.5 g every 8 hours), or Meropenem (1 g every 8 hours) combined with Vancomycin (15–20 mg/kg per dose every 8–12 hours) and Clindamycin (600–900 mg four times daily). Early, appropriate intervention is critical to improving survival rates and preventing the spread of the infection to adjacent tissues [5][12][13].

Surgery:

The primary treatment for necrotizing fasciitis is surgical intervention, and it is critical that no time be wasted in consulting a surgeon. The sooner the surgery is performed, the more favorable the outcome. The surgical approach requires a thorough and wide debridement of all necrotic tissues, and in some cases, a second look may be necessary to ensure that no infected tissue remains. Early surgical intervention can significantly reduce tissue loss and, in some cases, avert the need for amputation of gangrenous limbs. During debridement, it is essential to leave the surgical wound open, packed with moist gauze, and subject to frequent dressing changes. These changes should occur daily to facilitate the healing process and minimize complications. The removal of necrotic tissue accelerates recovery, with the patient's prognosis improving as more dead tissue is eliminated. However, careful judgment is required to differentiate between viable and non-viable tissue, as areas that appear normal may still be necrotic and require excision. In the majority of cases, any tissue that raises doubt regarding its viability should be removed. Once the necrotic tissue and pus are excised, hemodynamic stability is typically restored, and the patient's condition may improve. Throughout the procedure and recovery, patients should remain intubated and under close monitoring in a critical care setting. In some cases, repeated surgical debridements may be required, and meticulous attention should be paid to controlling hemorrhage during each surgical intervention [1][14][15].

Soft-tissue Reconstruction:

After the removal of all necrotic tissue and the appearance of granulation tissue, consultation with a plastic surgeon is essential. In many instances, primary wound closure is not feasible due to the extent of tissue damage, necessitating reconstructive techniques such as muscle flap closure. When there is insufficient natural skin available for grafting, synthetic alternatives may be required. Another adjunctive treatment option includes hyperbaric oxygen therapy, although its application is typically limited by the logistical challenges of transporting critically ill patients from the intensive care unit to a hyperbaric facility. While the use of hyperbaric oxygen for small wounds has been reported to be beneficial, there is limited evidence suggesting that it significantly enhances healing or prolongs survival in large wounds. Importantly, hyperbaric oxygen therapy should not be seen as a replacement for surgical debridement but rather as a complementary therapy. The use of this treatment modality may be most beneficial when the patient is stable, and some data suggest that it can contribute to improved outcomes and reduced mortality rates. However, it remains secondary to surgical intervention in the overall management of necrotizing fasciitis [1][14][15].

Differential Diagnosis:

Necrotizing fasciitis must be distinguished from several other conditions that may present with similar symptoms. These conditions include cellulitis, epididymitis, gas gangrene, orchitis, testicular torsion, and toxic shock syndrome. Each of these diagnoses should be considered in the differential diagnosis to ensure accurate and timely treatment. Clinical features, laboratory findings, and imaging can aid in distinguishing necrotizing fasciitis from these other infections, and a comprehensive evaluation is essential for guiding appropriate management. The early recognition of necrotizing fasciitis is paramount to reducing mortality and preventing severe complications associated with delayed treatment [1][14][15].

Prognosis:

Necrotizing fasciitis is a highly fatal infection, with mortality rates varying from 20% to 80%, depending on several factors. A poor prognosis is often associated with infections caused by specific streptococcal strains, advanced age, uncontrolled diabetes, immunosuppressive conditions, and delayed surgical intervention. Even among survivors, recovery is typically prolonged and accompanied by significant functional impairments. The severity of the infection, the timeliness of surgical intervention, and the presence of comorbid conditions all influence the overall outcome. Patients who receive immediate, aggressive treatment, including radical debridement and broad-spectrum antibiotics, have a higher chance of survival and recovery. However, despite medical advances, long-term outcomes remain challenging, and survivors

may experience a diminished quality of life due to the extensive nature of the tissue damage and the prolonged recovery process [16][17].

Complications:

Necrotizing fasciitis can lead to several severe complications, including multiorgan failure, septic shock, the loss of limbs, significant scarring, toxic shock, and, ultimately, death. These complications arise due to the rapid progression of the infection, the systemic response to sepsis, and the extensive tissue necrosis that often accompanies the condition. Multiorgan failure is a common complication, and patients may experience widespread dysfunction of vital organs, leading to life-threatening situations. The loss of an extremity, either due to gangrene or the need for amputation following necrosis, further complicates the patient's prognosis and recovery. Additionally, severe scarring from surgical debridement and the need for reconstructive surgery can result in long-term cosmetic and functional deficits. Toxic shock syndrome, as a result of the systemic spread of the infection, can lead to cardiovascular collapse and death if not promptly addressed. Overall, the complications of necrotizing fasciitis are numerous and grave, underscoring the need for early recognition and rapid intervention [1][14][15].

Other Issues:

Necrotizing fasciitis remains a life-threatening condition with mortality rates ranging from 20% to 80%. Key risk factors for poor outcomes include advanced age, the presence of resistant organisms, delays in diagnosis and treatment, multiorgan failure, and the location of the infection. Effective management requires timely and aggressive intervention, including surgical debridement and broad-spectrum antibiotic therapy. Delays in treatment often result in worsened outcomes, and patients with compromised immune systems or severe comorbidities are at particularly high risk. Awareness of these risk factors is critical for healthcare providers to recognize and respond to the condition appropriately. Multidisciplinary care involving surgeons, infectious disease specialists, intensivists, and other healthcare professionals is crucial for optimizing patient outcomes [1][14][15].

Enhancing Healthcare Team Outcomes:

Necrotizing fasciitis is a severe condition that necessitates a coordinated approach from a multidisciplinary healthcare team. The management of such a critical infection involves a range of specialists, including urologists, general surgeons, infectious disease experts, intensivists, nephrologists, and intensive care unit nurses. In addition, pharmacists play a crucial role in ensuring that the patient receives the correct antibiotic therapy based on culture results, while wound care nurses manage the large open wounds requiring frequent dressing changes. Nurses are often the first to recognize a patient in distress or experiencing severe pain, and their early intervention is crucial in alerting the surgical team. Patients should be kept NPO, adequately hydrated, and immediately placed on broad-spectrum antibiotics. As these patients are often in the ICU, the need for careful monitoring and a comprehensive treatment strategy is essential. Early, aggressive surgical debridement, appropriate antibiotic therapy, and intensive post-operative care are integral to improving survival rates and reducing the likelihood of severe complications. Collaborative efforts from all members of the healthcare team can significantly reduce mortality associated with necrotizing fasciitis [1][14][15].

Outcomes:

Necrotizing fasciitis is a critical disorder with a mortality rate ranging from 30% to 90%, influenced by multiple factors including the patient's age, the causative organism, and the speed of diagnosis and treatment. Certain strains of streptococcal bacteria are particularly associated with poor outcomes, while additional factors such as the patient's level of consciousness, presence of respiratory distress, renal failure, and acute respiratory distress syndrome (ARDS) also contribute to a grim prognosis. The best chance for survival lies in prompt and radical debridement, intravenous hydration, and the administration of broad-spectrum antibiotics. Even with successful treatment, many survivors face reduced life expectancy compared to age-matched individuals. The severity of the disease and its associated complications often lead to long-term health issues, even for those who survive the acute phase of the infection [16][17].

Nursing Diagnosis and Intervention Plans:

Necrotizing fasciitis (NF) is a life-threatening soft tissue infection characterized by the rapid progression of tissue necrosis, often leading to significant morbidity and mortality. Effective nursing interventions are crucial to improving patient outcomes, reducing complications, and promoting recovery. This comprehensive approach involves the identification of nursing diagnoses based on a thorough assessment of the patient's clinical status, as well as the implementation of intervention plans that target key physiological and psychosocial aspects of care [17].

Nursing Diagnoses

1. **Risk for Infection:** Given the nature of necrotizing fasciitis, patients are at a high risk for systemic infection. The rapid spread of infection within tissues and the associated immunocompromised state, especially in patients with diabetes or immunosuppression, necessitate vigilant monitoring. Nursing assessments should focus on early signs of sepsis, including fever, tachycardia, hypotension, and altered mental status. The presence of necrotic tissue and open surgical wounds further increases the risk of infection. Nurses must prioritize infection control measures, including sterile dressing changes, appropriate antimicrobial therapy, and the monitoring of lab results to detect signs of systemic infection such as elevated white blood cell count or positive blood cultures. Additionally, ensuring the patient's NPO status and administering IV fluids and antibiotics to manage septic shock is crucial to stabilize the patient.
2. **Acute Pain:** Pain is a common and significant symptom in patients with necrotizing fasciitis, often resulting from the invasive debridement procedures, the presence of tissue necrosis, and the surgical interventions required. This can be exacerbated by factors such as inadequate analgesia or poor tissue perfusion. Nurses should assess pain levels using a standardized pain scale and provide effective pain management strategies, including opioid analgesics, nonsteroidal anti-inflammatory drugs (NSAIDs), and adjuvant medications. Moreover, implementing non-pharmacological interventions such as repositioning, comfort measures, and relaxation techniques can help manage pain. Close monitoring for signs of inadequate pain relief, such as increased heart rate, anxiety, and restlessness, should prompt timely adjustments in the pain management plan.
3. **Impaired Skin Integrity:** Impaired skin integrity is another common nursing diagnosis for patients with necrotizing fasciitis, particularly given the extensive debridement procedures and the large, open wounds left after the removal of necrotic tissue. Nurses should evaluate the wound's characteristics regularly, including the size, depth, drainage, and any signs of infection. The implementation of an appropriate wound care regimen is essential to promote healing and prevent further complications. Wound care should focus on the use of sterile dressings, maintaining a moist wound environment, and providing regular changes to prevent infection and support tissue regeneration. Additionally, nutritional support is crucial, as protein and caloric intake are vital for tissue repair. Nurses must educate patients and caregivers about the importance of wound care and signs of infection to foster active involvement in the healing process.
4. **Imbalanced Nutrition: Less than Body Requirements:** Nutritional support plays a critical role in the recovery of patients with necrotizing fasciitis, especially those undergoing extensive surgical procedures. Patients may experience decreased appetite, nausea, or gastrointestinal distress due to the systemic effects of infection or the treatments involved. Nurses should assess the patient's nutritional intake, including monitoring for weight loss and changes in appetite. Ensuring the patient receives adequate protein, calories, vitamins, and minerals is paramount to support immune function, wound healing, and overall recovery. Enteral or parenteral nutrition may be required in cases where oral intake is insufficient. Collaboration with a dietitian to develop a personalized nutrition plan can optimize patient recovery and prevent malnutrition, which may delay healing.
5. **Deficient Knowledge:** Given the severe and often complex nature of necrotizing fasciitis, patients and their families often experience a significant lack of knowledge regarding the condition, its treatment

plan, and the long-term recovery process. Nurses play a key role in providing education, ensuring that the patient and family understand the nature of the disease, the surgical procedures involved, and the expected course of treatment. This includes educating the patient about the importance of early recognition of infection signs, the need for follow-up care, and proper wound care techniques. Additionally, nurses should provide psychosocial support to address any emotional distress, anxiety, or fear the patient may experience. Comprehensive education promotes patient autonomy and ensures they can actively participate in their recovery process.

Nursing Interventions

1. **Administering and Monitoring Antibiotics:** Effective antibiotic therapy is a cornerstone of necrotizing fasciitis treatment, as it targets the infection and helps prevent its spread. Nurses should ensure the timely administration of prescribed antibiotics, monitor for adverse reactions, and adjust the treatment plan based on culture and sensitivity results. Regular monitoring of vital signs, including temperature and blood pressure, is essential to assess the patient's response to therapy. Nurses should also monitor laboratory results for changes in white blood cell count, lactate levels, and renal function, all of which can indicate the severity of the infection or the patient's response to treatment.
2. **Implementing Pain Management Strategies:** Managing pain effectively is a central aspect of nursing care for patients with necrotizing fasciitis. Nurses should regularly assess the patient's pain level, using both subjective and objective data, and adjust pain management interventions accordingly. This may include the administration of opioids, NSAIDs, and local analgesia as well as providing non-pharmacological interventions such as heat or cold applications, relaxation exercises, and repositioning. Pain relief not only improves patient comfort but also contributes to faster recovery by reducing stress and promoting healing.
3. **Wound Care and Dressing Changes:** Nurses must perform regular wound assessments and ensure that appropriate wound care procedures are followed. This includes maintaining a sterile technique during dressing changes to reduce the risk of infection and promoting a moist wound environment to support tissue regeneration. Dressing changes should occur frequently, particularly in the early stages of treatment, to monitor for any signs of infection or complications. Collaboration with the surgical team is vital to ensure that the wound is healing appropriately and to determine the need for additional debridement or reconstructive surgery.
4. **Nutrition and Hydration Support:** Providing adequate nutrition and hydration is essential for patient recovery. Nurses should closely monitor the patient's intake and output, including the administration of IV fluids and electrolytes to maintain hydration. If the patient is unable to eat orally, enteral or parenteral nutrition may be indicated. In collaboration with a dietitian, nurses should ensure that the patient receives the appropriate balance of nutrients to support immune function and promote wound healing.
5. **Psychosocial Support and Education:** Due to the severe and potentially disfiguring nature of necrotizing fasciitis, patients and families often experience significant emotional distress. Nurses should provide psychosocial support by offering reassurance, addressing concerns, and involving the family in the care process. This includes explaining the disease process and recovery expectations in an understandable way and providing emotional support to help the patient and family cope with the stress of the illness. Family-centered care is essential to help the patient feel supported throughout the treatment and recovery stages.

Nursing diagnoses and interventions in the management of necrotizing fasciitis focus on addressing the critical physiological and psychosocial aspects of care. By identifying risk factors and implementing targeted interventions, nurses can significantly improve patient outcomes and support recovery. Pain management, wound care, infection control, and nutritional support are foundational to the success of treatment, while psychosocial support and education empower patients and families to actively participate in the care process. A collaborative, multidisciplinary approach is essential to providing comprehensive care and ensuring the best possible prognosis for patients with necrotizing fasciitis.

Conclusion:

Necrotizing fasciitis (NF) represents a critical medical emergency characterized by its rapid progression and potential for severe systemic involvement. Prompt identification and intervention are paramount to improving patient outcomes, as delays can result in significant morbidity and mortality. This aggressive infection, primarily caused by gram-positive cocci like *Staphylococcus aureus* and *Streptococcus* species, requires a multidisciplinary approach for effective management. Key components of treatment include early and aggressive surgical debridement to remove necrotic tissue and prevent the spread of infection. The LRINEC score and imaging modalities, such as computed tomography (CT), serve as valuable tools for early diagnosis, enabling timely initiation of surgical and medical interventions. Empirical broad-spectrum antibiotics, tailored based on microbiological findings, are critical to addressing the polymicrobial nature of NF. Nursing interventions play an essential role in patient recovery. Nurses are responsible for vigilant monitoring of systemic symptoms, managing pain, and supporting nutritional needs, particularly in the postoperative period. Intensive care unit (ICU) management is often necessary to address complications such as sepsis and hemodynamic instability. Additionally, patient education on wound care and follow-up is crucial in preventing recurrences and complications. Despite advancements in diagnostic and therapeutic strategies, NF remains a challenging condition due to its rapid progression and potential for systemic complications. Continued research is needed to enhance early detection methods, refine surgical techniques, and optimize antimicrobial regimens. Furthermore, education and training for healthcare providers, particularly in high-risk settings, are essential to improve outcomes. In conclusion, addressing NF requires a collaborative effort involving surgeons, intensivists, infectious disease specialists, and nursing staff. By leveraging existing diagnostic tools and adhering to evidence-based treatment protocols, healthcare providers can mitigate the devastating impacts of this condition and improve survival rates.

References:

1. Kim YH, Ha JH, Kim JT, Kim SW. Managing necrotising fasciitis to reduce mortality and increase limb salvage. *J Wound Care*. 2018 Sep 01;27(Sup9a):S20-S27.
2. Lange JH, Cegolon L. Comment on: Early clinical manifestations of vibrio necrotising fasciitis. *Singapore Med J*. 2018 Aug;59(8):449.
3. Heijkoop B, Parker N, Spernat D. Fournier's gangrene: not as lethal as previously thought? A case series. *ANZ J Surg*. 2019 Apr;89(4):350-352.
4. Erichsen Andersson A, Egerod I, Knudsen VE, Fagerdahl AM. Signs, symptoms and diagnosis of necrotizing fasciitis experienced by survivors and family: a qualitative Nordic multi-center study. *BMC Infect Dis*. 2018 Aug 28;18(1):429.
5. Khalid M, Junejo S, Mir F. Invasive Community Acquired Methicillin-Resistant *Staphylococcus aureus* (CA-MRSA) Infections in Children. *J Coll Physicians Surg Pak*. 2018 Sep;28(9):S174-S177.
6. Fernando SM, Tran A, Cheng W, Rochwerf B, Kyeremanteng K, Seely AJE, Inaba K, Perry JJ. Necrotizing Soft Tissue Infection: Diagnostic Accuracy of Physical Examination, Imaging, and LRINEC Score: A Systematic Review and Meta-Analysis. *Ann Surg*. 2019 Jan;269(1):58-65.
7. Fais P, Viero A, Viel G, Giordano R, Raniero D, Kusstatscher S, Giraudo C, Cecchetto G, Montisci M. Necrotizing fasciitis: case series and review of the literature on clinical and medico-legal diagnostic challenges. *Int J Legal Med*. 2018 Sep;132(5):1357-1366.
8. Yaşar NF, Uylaş MU, Badak B, Bilge U, Öner S, İhtiyar E, Çağa T, Paşaoğlu E. Can we predict mortality in patients with necrotizing fasciitis using conventional scoring systems? *Ulus Travma Acil Cerrahi Derg*. 2017 Sep;23(5):383-388.
9. Ballesteros-Betancourt JR, García-Tarriño R, Ríos-Guillermo J, Rodríguez-Roiz JM, Camacho P, Zumbado-Dijeres A, Domingo-Trepas A, Llusá-Pérez M, Combalia-Aleu A, García-Ramiro S, Soriano-Viladomiu A. Necrotizing fasciitis attended in the Emergency Department in a tertiary Hospital: Evaluation of the LRINEC scale. *Rev Esp Cir Ortop Traumatol*. 2017 Jul-Aug;61(4):265-272.
10. Bonne SL, Kadri SS. Evaluation and Management of Necrotizing Soft Tissue Infections. *Infect Dis Clin North Am*. 2017 Sep;31(3):497-511.
11. Semenič D, Kolar P. Fournier's Gangrene Does Not Spare Young Adults. *Wounds*. 2018 Jul;30(7):E73-E76.

12. Abass-Shereef J, Kovacs M, Simon EL. Fournier's Gangrene Masking as Perineal and Scrotal Cellulitis. *Am J Emerg Med*. 2018 Sep;36(9):1719.e1-1719.e2.
13. Baraket O, Triki W, Ayed K, Hmida SB, Lahmidi MA, Baccar A, Bouchoucha S. [Therapeutic factors affecting the healing process in patients with gangrene of the perineum]. *Pan Afr Med J*. 2018;29:70.
14. Ioannidis O, Kitsikosta L, Tatsis D, Skandalos I, Cheva A, Gkioti A, Varnalidis I, Symeonidis S, Savvala NA, Parpoudi S, Paraskevas GK, Pramateftakis MG, Kotidis E, Mantzoros I, Tsalis KG. Fournier's Gangrene: Lessons Learned from Multimodal and Multidisciplinary Management of Perineal Necrotizing Fasciitis. *Front Surg*. 2017;4:36.
15. Ray-Zack MD, Hernandez MC, Younis M, Hoch WB, Soukup DS, Haddad NN, Zielinski MD. Validation of the American Association for the Surgery of Trauma emergency general surgery grade for skin and soft tissue infection. *J Trauma Acute Care Surg*. 2018 Jun;84(6):939-945.
16. Gawaziuk JP, Strazar R, Cristall N, Logsetty S. Factors predicting health-related quality of life following necrotizing fasciitis. *J Plast Reconstr Aesthet Surg*. 2018 Jun;71(6):857-862.
17. Wallace, H. A., & Perera, T. B. (2023). Necrotizing fasciitis. In *StatPearls [Internet]*. StatPearls Publishing.

التهاب اللقافة الناصر: حالة جلدية عدوانية - نظرة محدثة، التشخيص، العلاج، والتدخلات التمريضية

الملخص:

الخلفية: التهاب اللقافة الناصر (NF) هو عدوى سريعة التطور في الأنسجة الرخوة تسبب تدميرًا واسعًا للأنسجة. يؤدي سببه المتعدد الميكروبات وارتباطه بأمراض مزمنة مثل السكري وإدمان الكحول إلى زيادة شدته. وعلى الرغم من ندرته، إلا أن NF يحمل معدلات عالية من الممراضة والوفيات، مما يستدعي اهتمامًا طبيًا فوريًا.

الهدف: تقدم هذه المقالة نظرة محدثة حول NF، مع التركيز على التشخيص، العلاج، والتدخلات التمريضية لتحسين نتائج المرضى.

الطرق: تم إجراء مراجعة شاملة للأدبيات الحديثة المتعلقة بمسببات NF، الفيزيولوجيا المرضية، استراتيجيات التشخيص والعلاج. شمل ذلك فحص أدوات التقييم السريري، وسائل التصوير، الإجراءات الجراحية، والأنظمة المضادة للميكروبات. كما تم مراجعة التدخلات التمريضية، بما في ذلك مراقبة المرضى ورعايتهم بعد العمليات الجراحية.

النتائج: يشمل NF بشكل رئيسي المكورات إيجابية الجرام، مثل المكورات العنقودية الذهبية وأنواع المكورات العقدية، لكن العدوى متعددة الميكروبات شائعة. يؤدي التشخيص المبكر باستخدام أدوات مثل مؤشر المخاطر المخبرية للعدوى الناصرة (LRINEC) ووسائل التصوير إلى تحسين النتائج بشكل كبير. يعد التنظيف الجراحي، العلاج المضاد للميكروبات المكثف، والرعاية في وحدات العناية المركزة مكونات أساسية للعلاج. تلعب التدخلات التمريضية دورًا حيويًا في إدارة الألم، ضمان الدعم الغذائي، ومراقبة المضاعفات.

الخاتمة: التعرف المبكر والتدخل السريع في حالات NF ضروري لتقليل معدلات المرض والوفيات. يتطلب العلاج الشامل تعاونًا متعدد التخصصات، حيث يلعب الممرضون دورًا رئيسيًا في رعاية المرضى وتعافيهم. يجب أن تركز الأبحاث المستقبلية على تحسين أدوات التشخيص وبروتوكولات العلاج لتعزيز النتائج.

الكلمات المفتاحية: التهاب اللقافة الناصر، عدوى الأنسجة الرخوة، التشخيص، التنظيف الجراحي، التدخلات التمريضية، مؤشر LRINEC.